Solid papillary carcinoma of the breast with neuroendocrine features in a pregnant woman

Robert Jach ¹, Tomasz Piskorz ¹, Dominik Przeszlakowski ¹, Hubert Huras ¹, Kazimierz Pityński ¹, Lech Kołodziejski ¹, Janusz Ryś ³, Wojciech M. Wysocki ³, Wojciech Szczepański ², Tomasz Milewicz ¹, Małgorzata Radoń-Pokracka ¹, Olivia Dziadek ¹, Bartlomiej Galarowicz ¹

- 1 Department of Gynecology and Obstetrics, Jagiellonian University Medical College, Krakow, Poland
- 2 Department of Pathomorphology, Jagiellonian University Medical College, Krakow, Poland
- 3 Center of Oncology, Maria Skłodowska Curie Memorial Institute, Krakow, Poland

Correspondence to: Robert Jach, MD.

Department of Obstetrics and Gynecology, Jagiellonian University Medical College

23 Kopernika str., 31-501 Krakow, Poland.

TEL: +48 12 4248560; FAX: +48 12 4248584; E-MAIL: jach@cm-uj.krakow.pl

Key words: solid papillary carcinoma; breast tumor; pregnancy

Neuroendocrinol Lett 2011; **32**(4):405–407 **PMID:** 21876491 NEL320411C02 © 2011 Neuroendocrinology Letters • www.nel.edu

Abstract

Solid papillary carcinoma, a special form of breast carcinoma with neuroendocrine differentiation, usually presents in women aged 60 years or more. (Koern 2010). According to our best knowledge, we present the second case of such a tumor in pregnant women.

CASE

In September of 2010, a 28-year-old Caucasian woman was referred to our center in her 31st week of first pregnancy. She developed a palpable mobile tumor in her lower internal quadrant of the left breast, 1.5 cm in diameter, which was diagnosed by her primary care obstetrician during a routine 3rd trimester breast clinical examination. Sonography revealed the nodule to have suspicious characteristics. The lymph nodes in the left axillary fossa were unsuspected.

The ultrasonography guided high-speed core biopsy of the lump revealed a DCIS of the breast. She was treated with lumpectomy and axillary lymph node resection in the 31st week of gestation.

The chormogranin A level initially was 4.6 nmol/l, FT4 – 1.10 ng/dl, TSH – 0.8126 μ IU/ml.

Macroscopically, a well circumscribed tumour (Figure 1), 11 mm in diameter, was removed within a $40 \times 30 \times 20$ mm breast tissue fragment. Based on histological and immunohistochemical studies, the diagnosis of solid papillary breast carcinoma

with focal neuroendocrine immunophenotype was settled. Histological study revealed the neoplasm to be built of solid nests of atypical epithelial cells (Figure 2), which were characterized by light or moderate polymorphism, mucin droplets in cytoplasm, and abundant mitotic activity. They presented a strong expression of cytokeratin CK7 (Figure 3), and estrogen receptor (ER) in nearly all tumor cells. The reactions against progesterone receptor, chromogranin A (Figure 4), and Ki67 protein gave positive results in 30%, 20% and 40% of neoplastic cells, respectively. There was no reaction to HER2 receptor.

The personal and familial history of our patient was negative for breast cancer. At the time of evaluation, our patient was in good general condition. The obstetrical status was: a single fetus in cephalic presentation, the biophysical status of the fetus and uterus was adequate to gestational age with estimated fetal weight of 1890 g; normal, Grade 2 placenta attached to the posterior uterine wall with

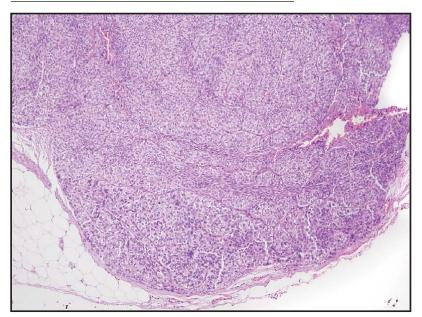

Fig. 1. Well circumscribed tumour.

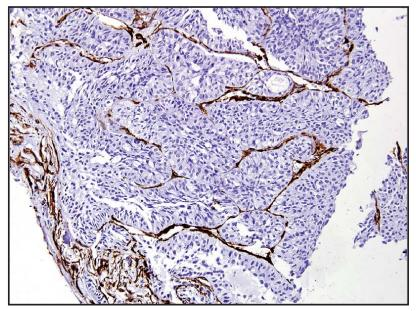

Fig. 2. Atypical epithelial cells.

a normal amount of amniotic fluid. The anatomy of the fetus, umbilical cord and placenta were within normal range. At 31 weeks of gestation, based on OGTT, she was diagnosed with Diabetes Type G/B (fasting glucose level – 7.34 mmol/l, and 8.06 mmol/l, 120 minutes after 75 g glucose load). The abdominal ultrasound examination revealed no pathology. The patient was treated with 3 injections of a rapid insulin analogue and 2 injections of isophane insulin. A metabolic wellness status was reached with diabetic diet (1800 kcal/6 meals) and 22 units of insulin/24 hrs. She was diagnosed with Barlow syndrome and Wolf Parkinson White syndrome.

She delivered at 36 + 2 weeks of gestation vaginally. She delivered a healthy girl $3\,060g/52$ cm, 10 points of Apgar score.

Our patient had SLN dissection on the ipsilateral axilla (4 nodes with maximum radioisotope signaling of 1100) – which were histo-

logically negative. The patient had axillary lymph nodes irradiated, and was regionally treated with Anthracycline-based chemotherapy concurrently with TAM hormone therapy.

Our patient is in good health with a Performance Status 0 (ECOG). A thorough examination (breast mammography, abdominal ultrasound, total-body computerized tomography, bone scintigraphy, pelvic and transvaginal ultrasound and PET) showed no evidence of metastases.

DISCUSSION

Solid papillary carcinoma (SPC) is an uncommon breast neoplasm representing approximately 1-1.5% of breast malignant tumours (Kuroda et al. 2010). It can be considered both as a distinctive form of papillary carcinoma (Hardisson et al. 2003) as well as peculiar subtype of neuroendocrine breast carcinoma (Righi et al. 2010). According to WHO 2003 classification, SPC is a rare variant of intraductal carcinoma (Otsuki et al. 2007); however most SPC cases do not present the immunohistochemical staining for myoepithelial markers in spite of a wellcircumscribed non-invasive histological appearance (Nicolas et al. 2007). Importantly, the ultrastructural studies did not reveal the presence of myoepithelial cells in the region of neoplastic cells (Dickersin et al. 1997).

Solid papillary breast carcinomas are characterized by distinctive morphological and immunohistochemical features. They are composed of circumscribed large cellular nodules, separated by bands of dense fibrosis (Otsuki et al. 2007). The tumor cells express a positive reaction to estrogen and progesterone receptors, as well as at least focal cytoplasmic positivity for chromogranin A or synaptophysin (Wei et al. 2006). Although neuroendocrine differentiation is often described to be specific for SPC and many authors have stressed the importance of using special staining for neuroendocrine markers to differentiate between SPC and other types of DCIS (Maluf & Koerner, 1995; Kanbayashi et al. 2001), the positivity for neuroendocrine markers does not necessarily confirm a diagnosis of SPC (Otsuki et al. 2007). Yet some authors reported that a few cases do not exhibit neuroendocrine differentiation (Tsang & Chan 1996).

Solid papillary carcinoma of the breast tends to occur in older women. In the series of 58 cases of SPC, the mean age of patients was 72 years and in the other three reports presenting 20 cases each, the mean age of patients was 66 years (Otsuki *et al.* 2007; Wei *et al.* 2006). However, there are sporadic reports of a young female diagnosed even in their second decade of life (Jaffer *et al.* 2004). To our knowledge, there was only one case of SPC of the breast reported in a pregnant woman (Jaffer *et al.* 2004).

Follow-up data of few studies suggested that SPC often carried an indolent clinical behaviour and favourable prognosis (Otsuki et al. 2007; Wei et al. 2006). Lymph node metastases were uncommon and generally limited to cases with coexisting invasive components (Nassar et al. 2006). Such an additional invasive component of SPC can consist of the histological texture typical for invasive neuroendocrine cell carcinoma or mucinous carcinoma (Otsuki et al. 2007). Otsuki et al. reported a better prognosis of SPC even associated with invasive cancer. The 5-year disease - free survival rate was 93.4% and 83.0% for grade 1 and grade 2 Breast Cancer. Since nothing is known about the prognosis of SPC diagnosed in pregnant women, a large-scale follow-up study would be of great value.

REFRENCES

- Dickersin GR, Maluf HM, Koerner FC (1997) Solid papillary carcinoma of breast: An ultrastructural study. Ultrastruct. Pathol. 21: 153–161.
- 2 Hardisson D, González-Peramato P, Perna C, Cuevas J, Sánchez-Fernández de la Vega J (2003) Fine needle aspiration cytology of solid papillary carcinoma of the breast. A report of four cases. Acta Cytol. 47(2): 259–64.
- 3 Jaffer S, Chen X, Lee L, Bleiweiss IJ (2004) Pleomorphic solid and cystic papillary carcinoma of the breast: two cases occurring in young women. Ann Diagn Pathol. 8(3): 126–9.
- 4 Kanbayashi C, Oka K, Hakozaki H (2001) Solid papillary carcinoma of the breast: Report of two cases. Ultrastruct Pathol. **25**: 147–52.
- 5 Koern F (2010) Papilloma and papillary carcinoma. Seminars in Diagnostic Pathology. 27: 13–30.
- 6 Kuroda N, Fujishima N, Inoue K, Ohara M, Mizuno K, Lee GH (2010) Solid papillary carcinoma of the breast: imprint cytological and histological findings. Med Mol Morphol. 43(1): 48–52.
- 7 Maluf HM, Koerner FC (1995) Solid papillary carcinoma of the breast. A form of intraductal carcinoma with endocrine differentiation frequently associated with mucinous carcinoma. Am J Surg Pathol. 19: 1237–44.

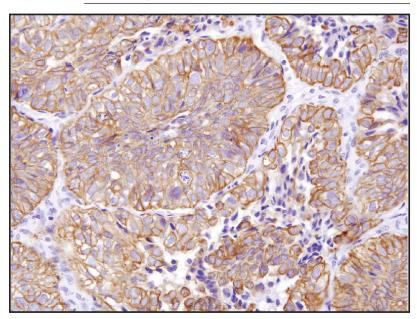

Fig. 3. Positive immunohistochemical reaction to cytokeratin 7.

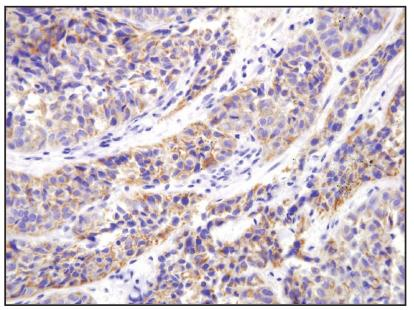

Fig. 4. positive reaction to chromogranin A - magnif. 40×

- Nassar H, Quereshi H, Volkanadsay N, Visscher D (2006) Clinicopathologic analysis of solid papillary carcinoma of the breast and associated invasive carcinomas. Am J Surg Pathol. 30: 501–7.
- 9 Dickersin GR, Maluf HM, Koerner FC (1997) Solid papillary carcinoma of breast: An ultrastructural study. Ultrastruct. Pathol; **21**: 153–161.
- 10 Otsuki Y, Yamada M, Shimizu S, Suwa K, Yoshida M, Tanioka F, Ogawa H, Nasuno H, Serizawa A, Kobayashi H (2007) Solid-papillary carcinoma of the breast: clinicopathological study of 20 cases. Pathol Int. 57(7): 421–9.
- 11 Righi L, Sapino A, Marchiò C, Papotti M, Bussolati G (2010) Neuroendocrine differentiation in breast cancer: established facts and unresolved problems. Semin Diagn Pathol. **27**(1): 69–76.
- 12 Tsang WY, Chan JK (1996) Endocrine ductal carcinoma in situ (E-DCIS) of the breast. A form of low-grade DCIS with distinctive clinicopathologic and biologic characteristic. Am J Surg Pathol. **209**: 21–43.
- 13 Wei B, Bu H, Chen HJ, Zhang HY, Li XJ (2006) Clinicopathologic study of solid papillary carcinoma of breast. Zhonghua Bing Li Xue Za Zhi. **35**(10): 589–93.